Methods



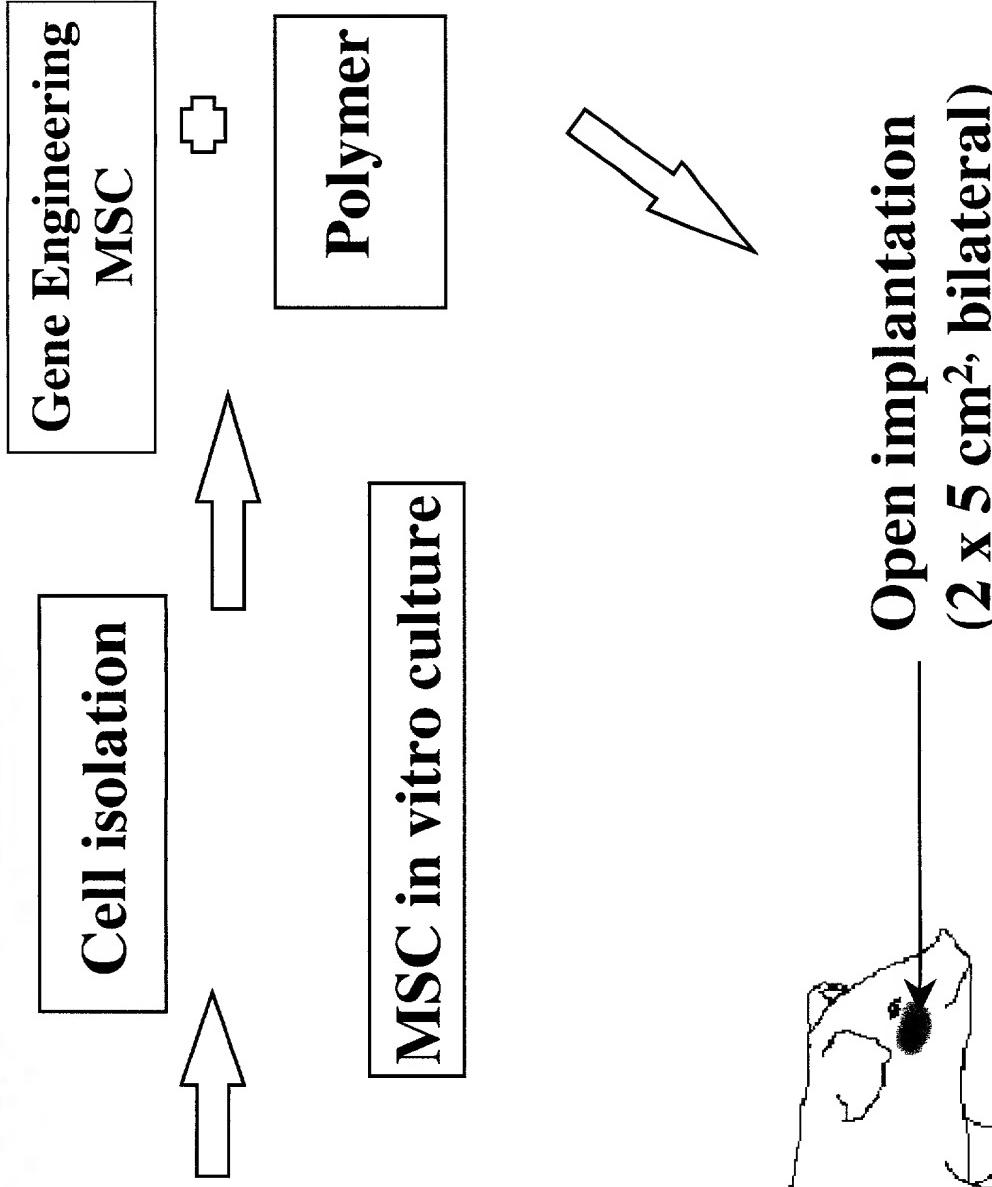

Aspiration bone
marrow from iliac
crest

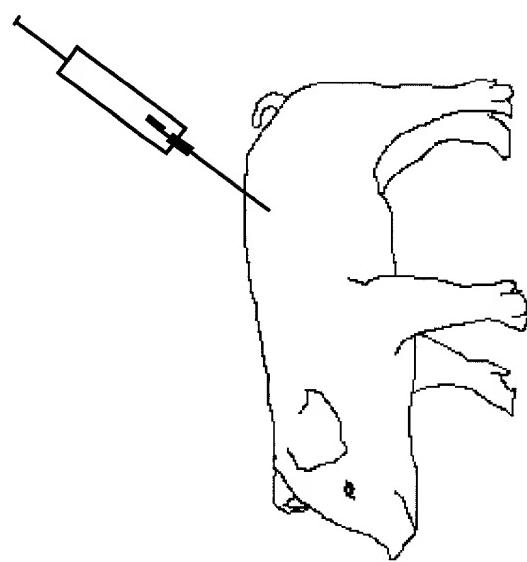

Fig. 1

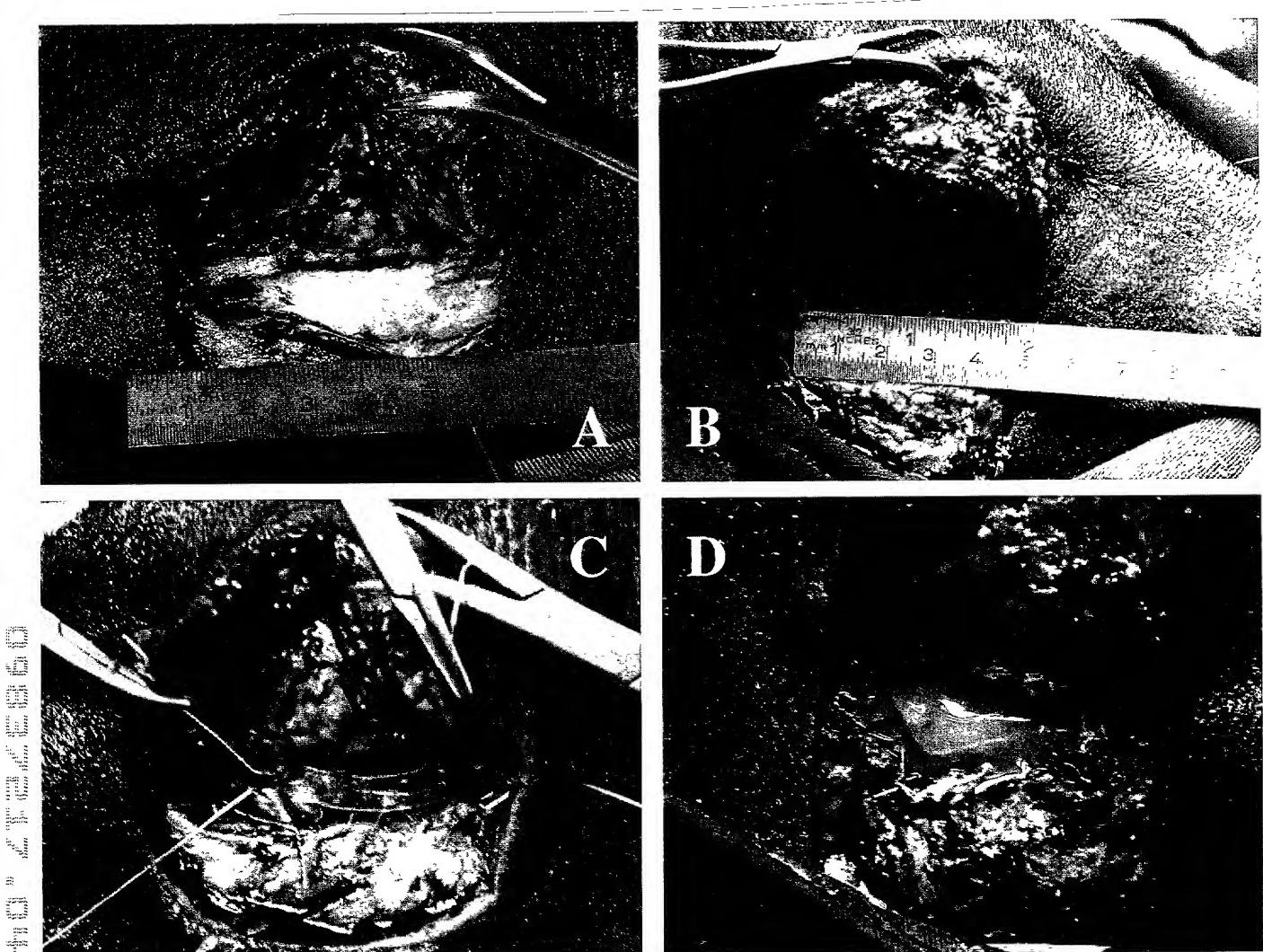

Fig. 2

TITLE: COMPOSITIONS AND METHODS FOR THE REPAIR
AND CONSTRUCTION OF BONE AND OTHER TISSUE
INVENTOR: DR. CHIA NING CHANG
DOCKET NO.: 01779784



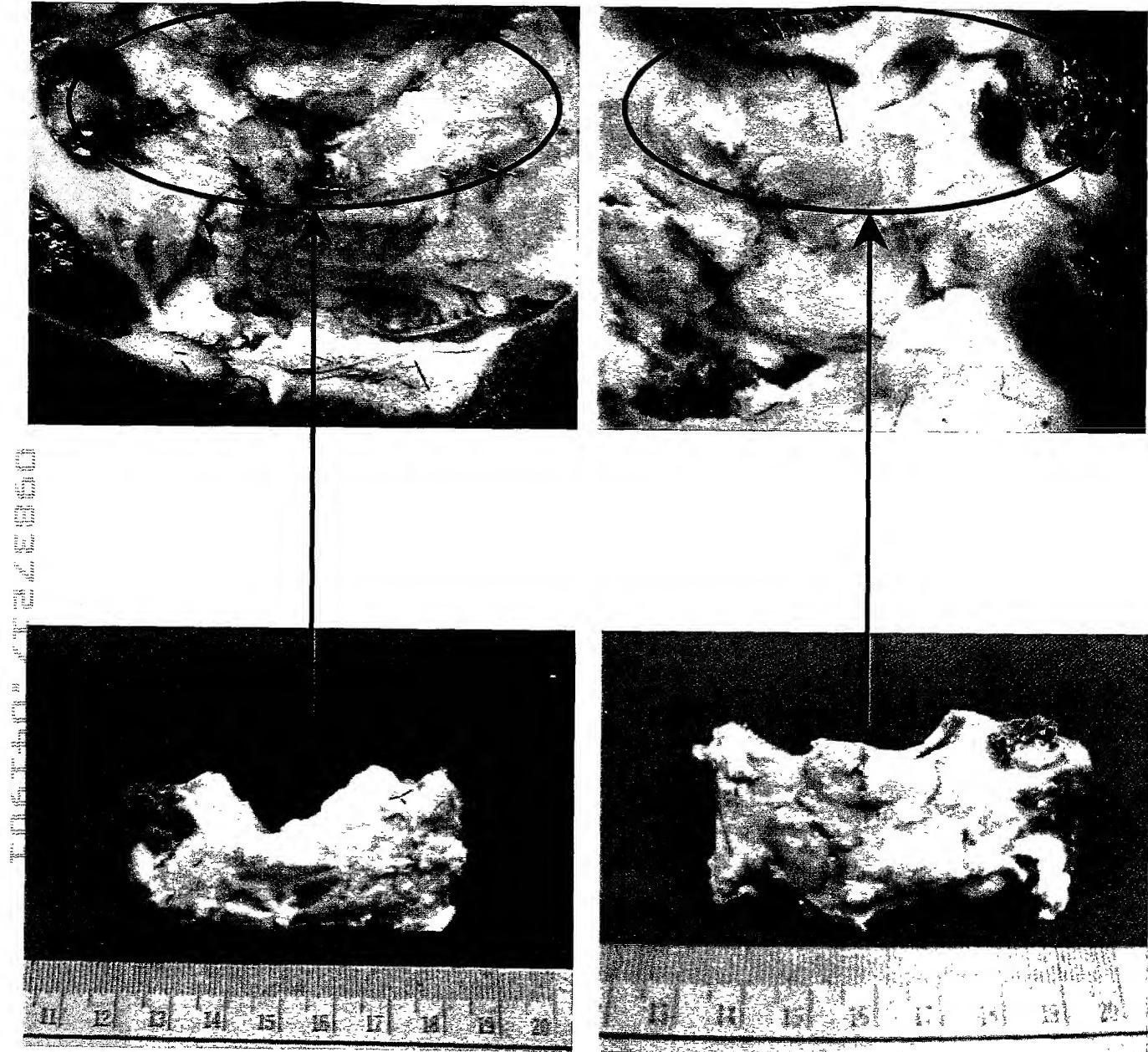

Con

Exp

Fig. 3

Con



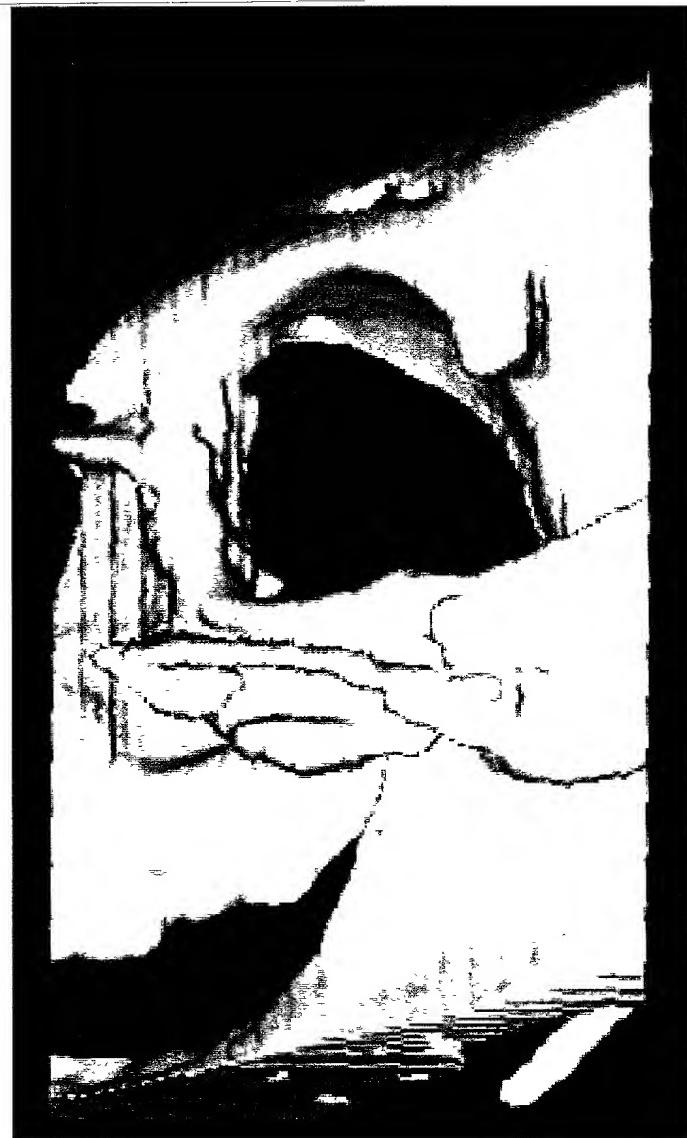

Exp

Fig. 4



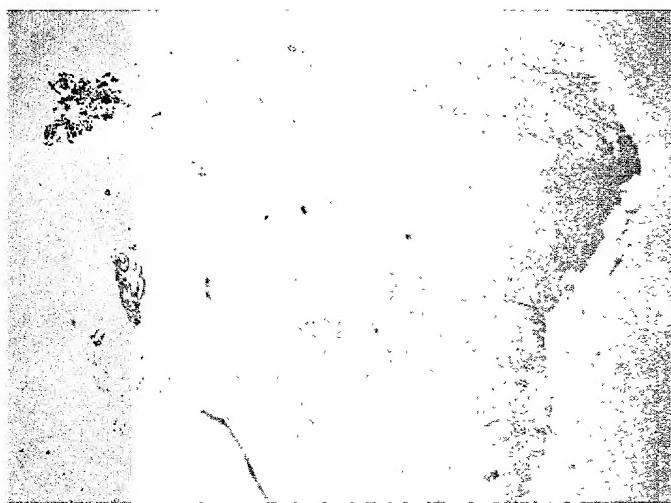

He stain Con 40X



He stain Exp 40X



Von Kossa Exp 40X



Von Kossa Exp 100X

Fig. 5

TITLE: COMPOSITIONS AND METHODS FOR THE REPAIR
AND CONSTRUCTION OF BONE AND OTHER TISSUE
INVENTOR: DR. CHIA NING CHANG
DOCKET NO.: 01779784

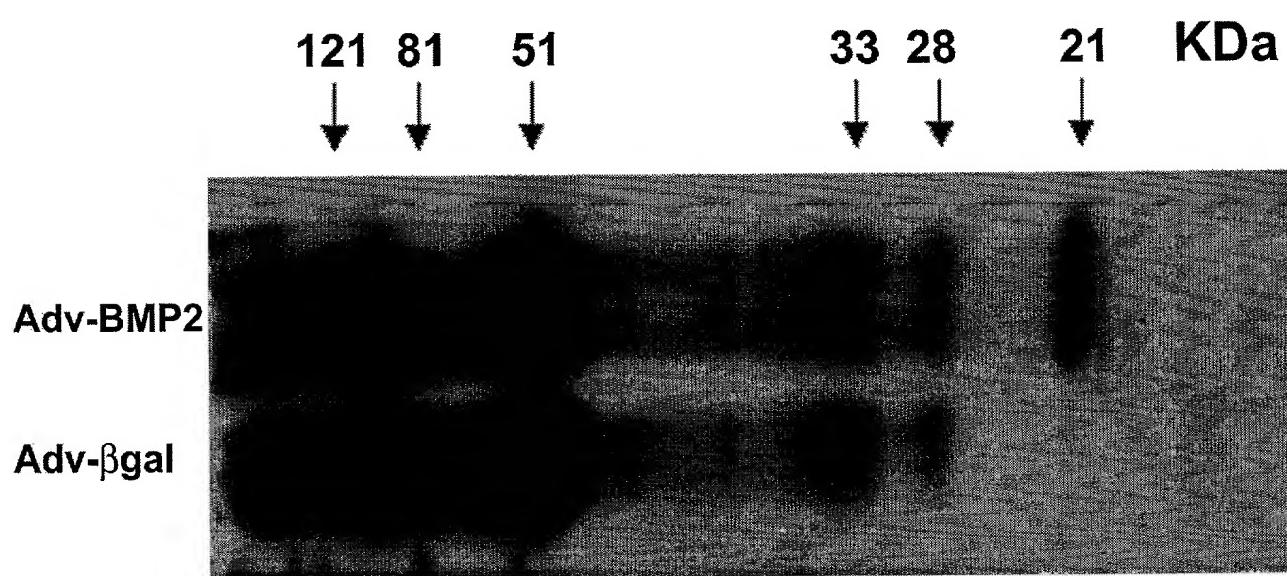

FIG. 6

12804666.1 41801 1202C 042

TITLE: COMPOSITIONS AND METHODS FOR THE REPAIR
AND CONSTRUCTION OF BONE AND OTHER TISSUE
INVENTOR: DR. CHIA NING CHANG
DOCKET NO.: 01779784

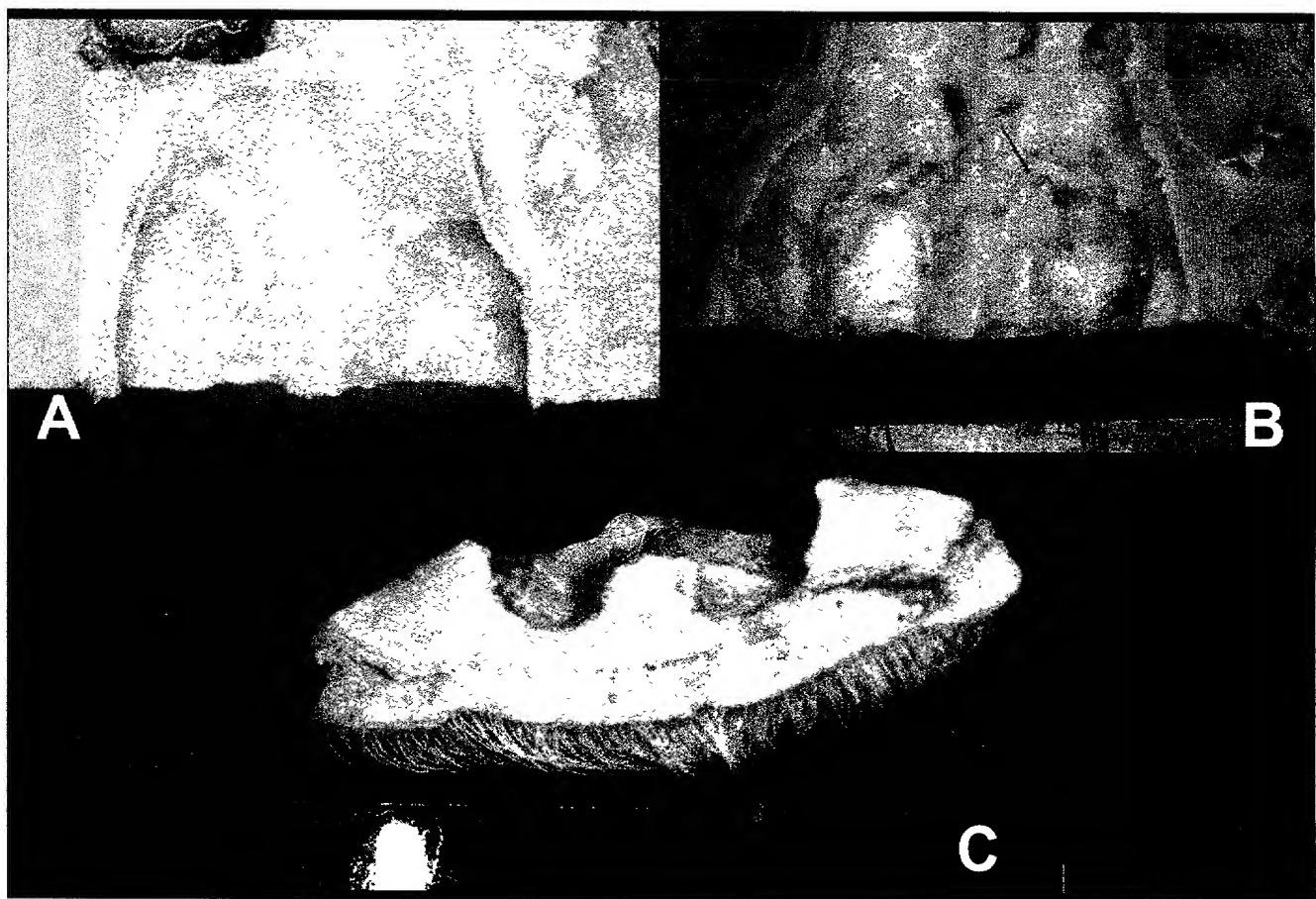

卷之三

12804684.1 41801 1405C 042

FIG. 7

**TITLE: COMPOSITIONS AND METHODS FOR THE REPAIR
AND CONSTRUCTION OF BONE AND OTHER TISSUE**
INVENTOR: DR. CHIA NING CHANG
DOCKET NO.: 01779784



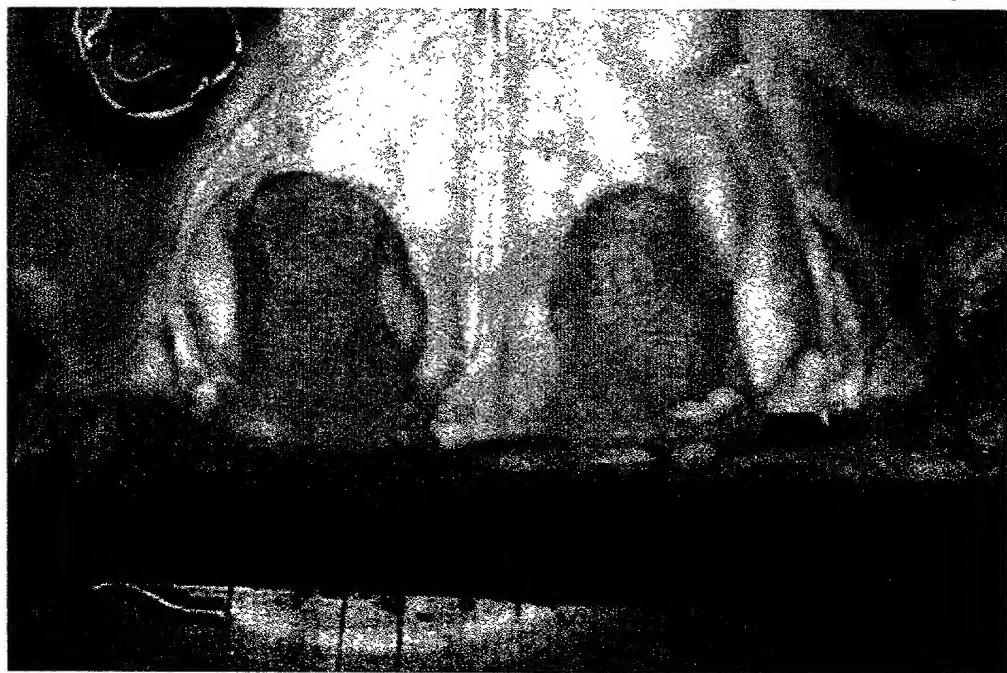

A



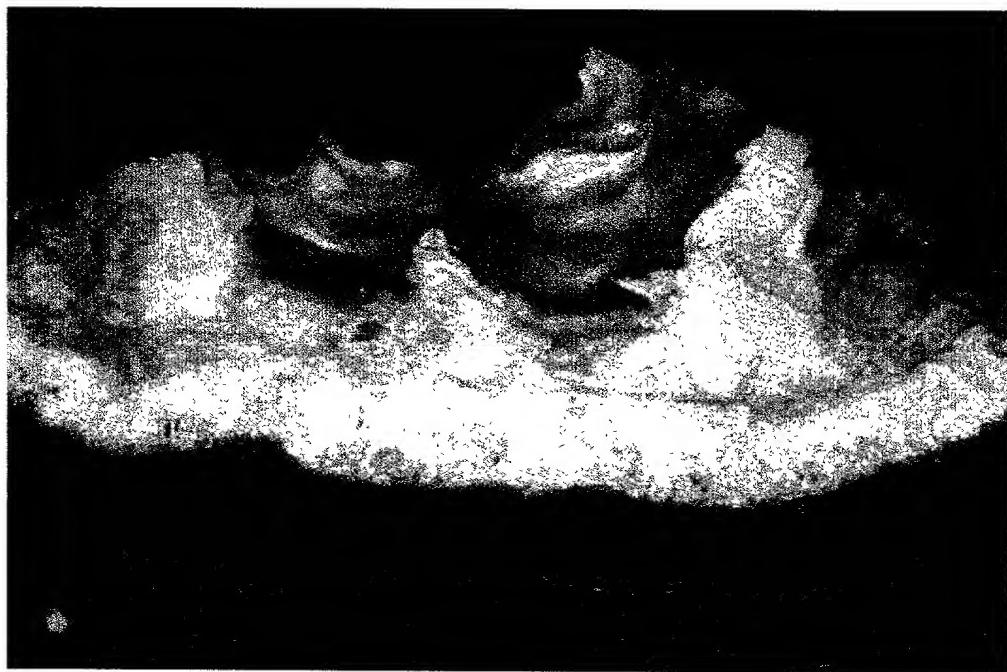

B

12804678.1 41801 1410C 042

FIG. 8

**TITLE: COMPOSITIONS AND METHODS FOR THE REPAIR
AND CONSTRUCTION OF BONE AND OTHER TISSUE**
INVENTOR: DR. CHIA NING CHANG
DOCKET NO.: 01779784

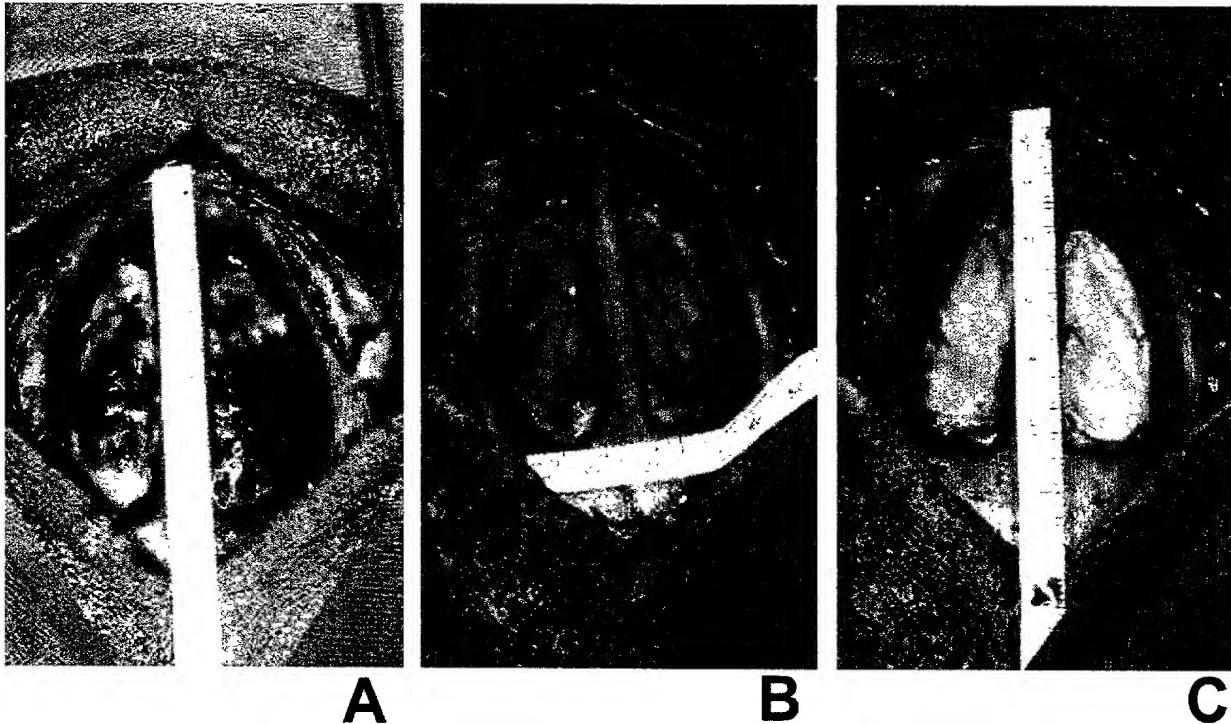

FIG. 9

TITLE: COMPOSITIONS AND METHODS FOR THE REPAIR
AND CONSTRUCTION OF BONE AND OTHER TISSUE
INVENTOR: DR. CHIA NING CHANG
DOCKET NO.: 01779784



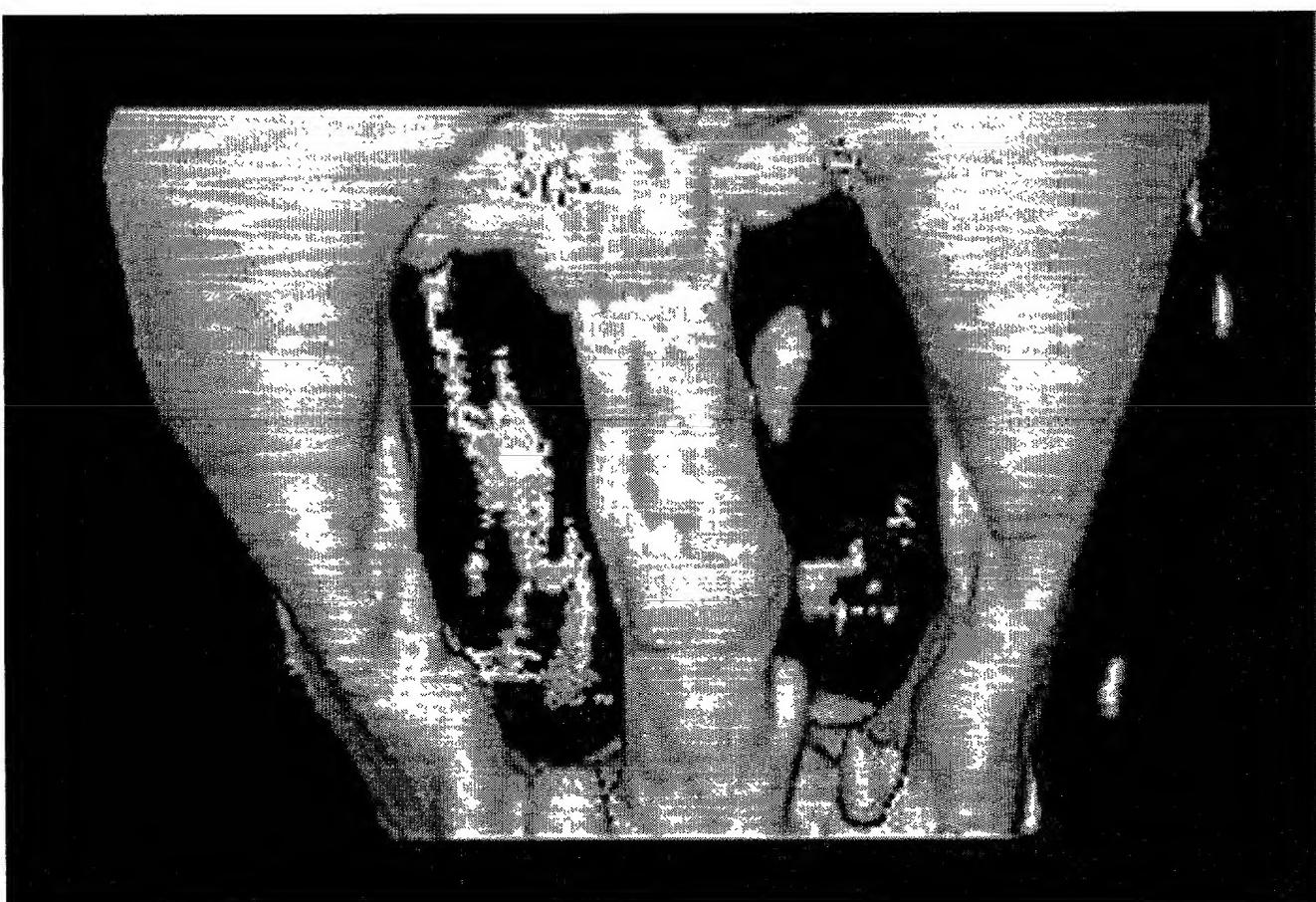

12804688.1 41801 1221C 042

FIG. 12/10

TITLE: COMPOSITIONS AND METHODS FOR THE REPAIR
AND CONSTRUCTION OF BONE AND OTHER TISSUE
INVENTOR: DR. CHIA NING CHANG
DOCKET NO.: 01779784



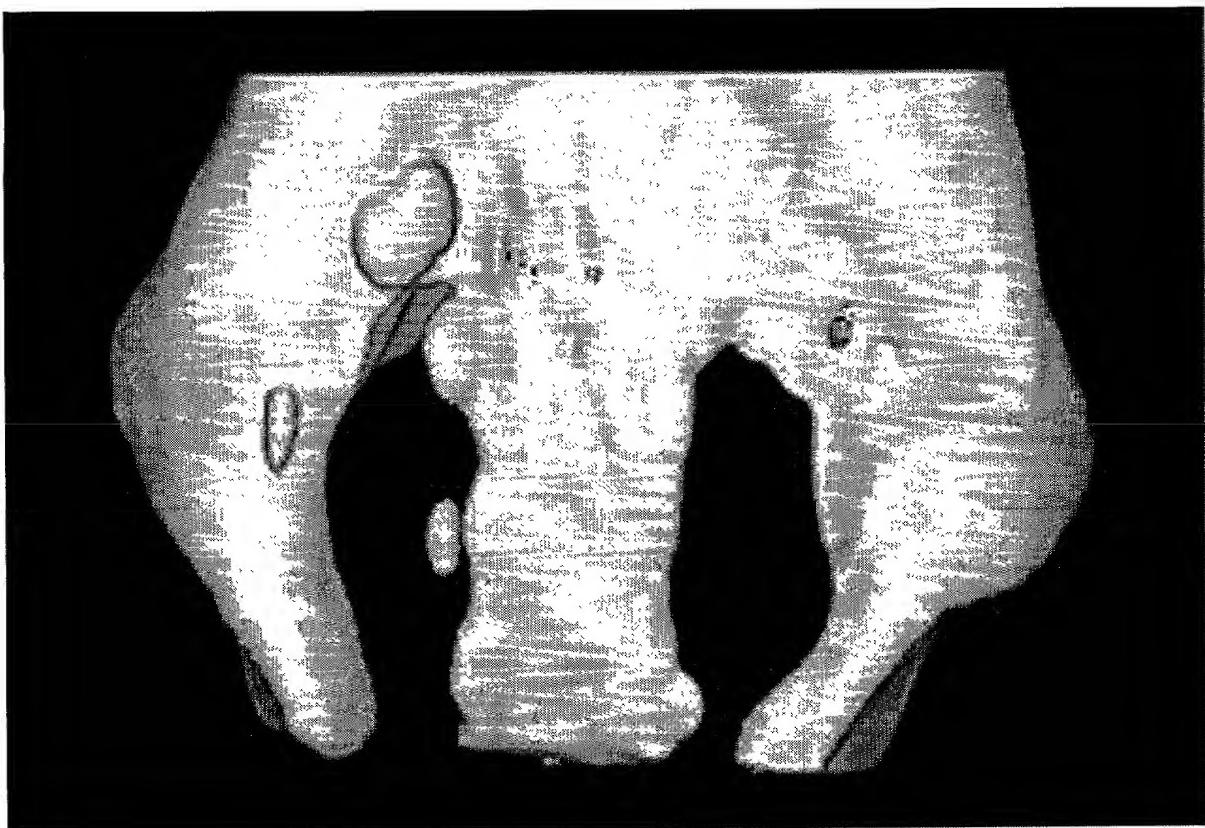

12804690.1 41801 1237C 042

FIG. 11

TITLE: COMPOSITIONS AND METHODS FOR THE REPAIR
AND CONSTRUCTION OF BONE AND OTHER TISSUE
INVENTOR: DR. CHIA NING CHANG
DOCKET NO.: 01779784



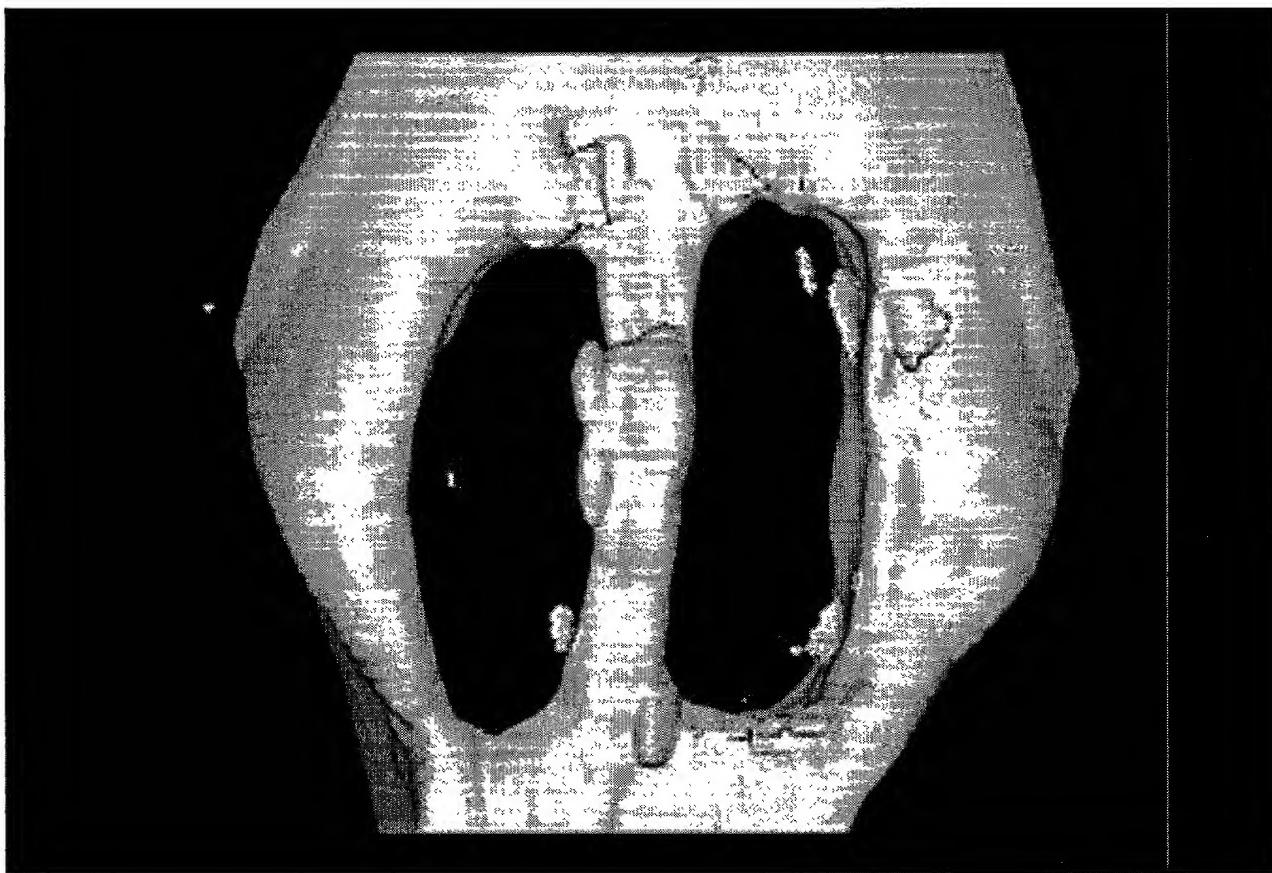

12804694.1 41801 1239C 042

FIG. 12

TITLE: COMPOSITIONS AND METHODS FOR THE REPAIR
AND CONSTRUCTION OF BONE AND OTHER TISSUE
INVENTOR: DR. CHIA NING CHANG
DOCKET NO.: 01779784



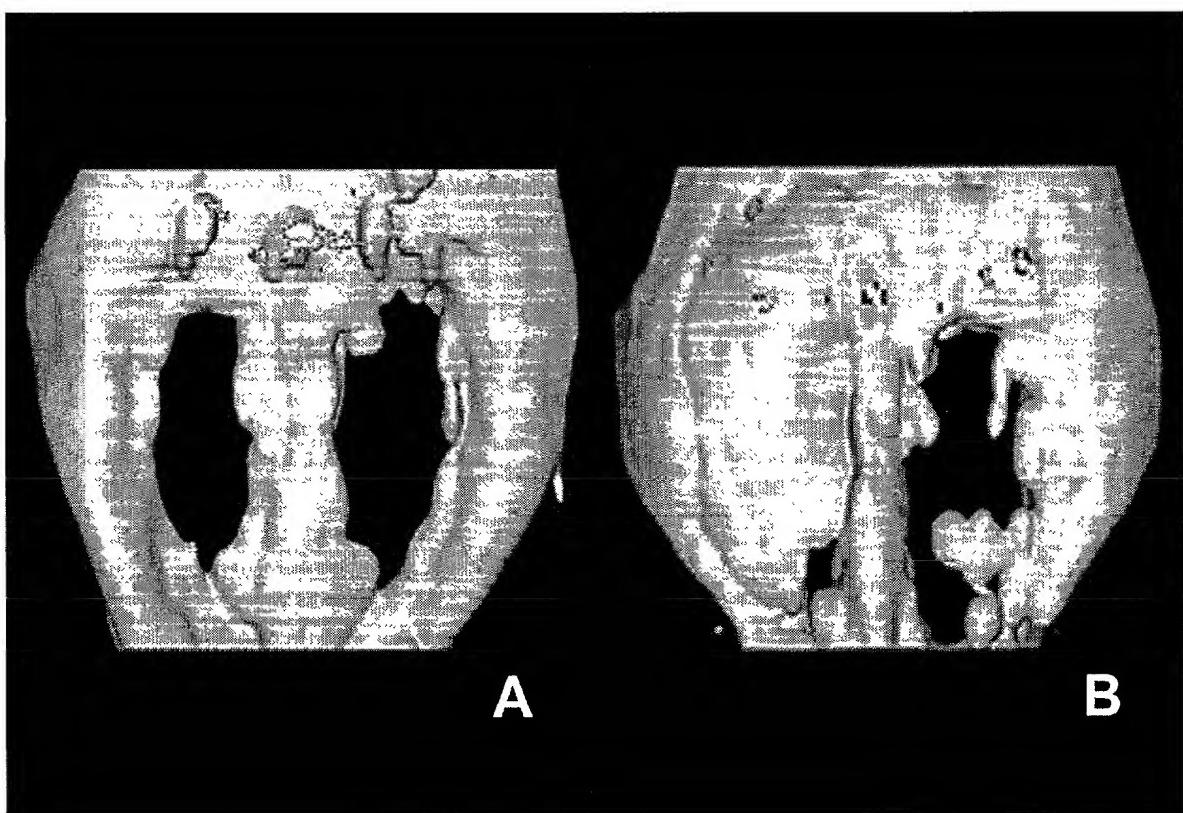

**TITLE: COMPOSITIONS AND METHODS FOR THE REPAIR
AND CONSTRUCTION OF BONE AND OTHER TISSUE**
INVENTOR: DR. CHIA NING CHANG
DOCKET NO.: 01779784



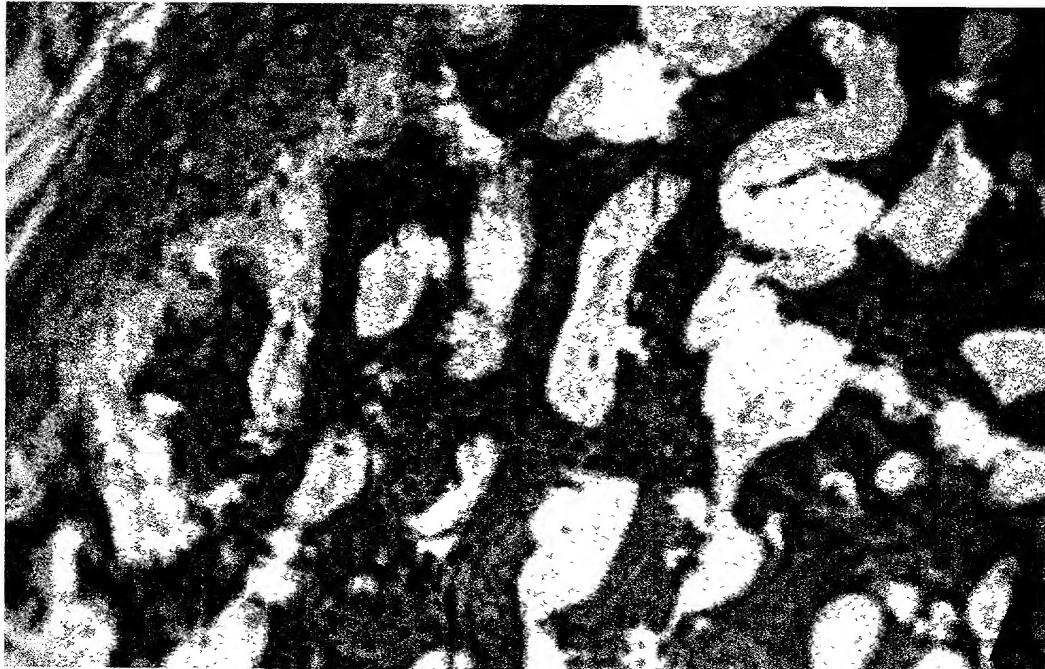

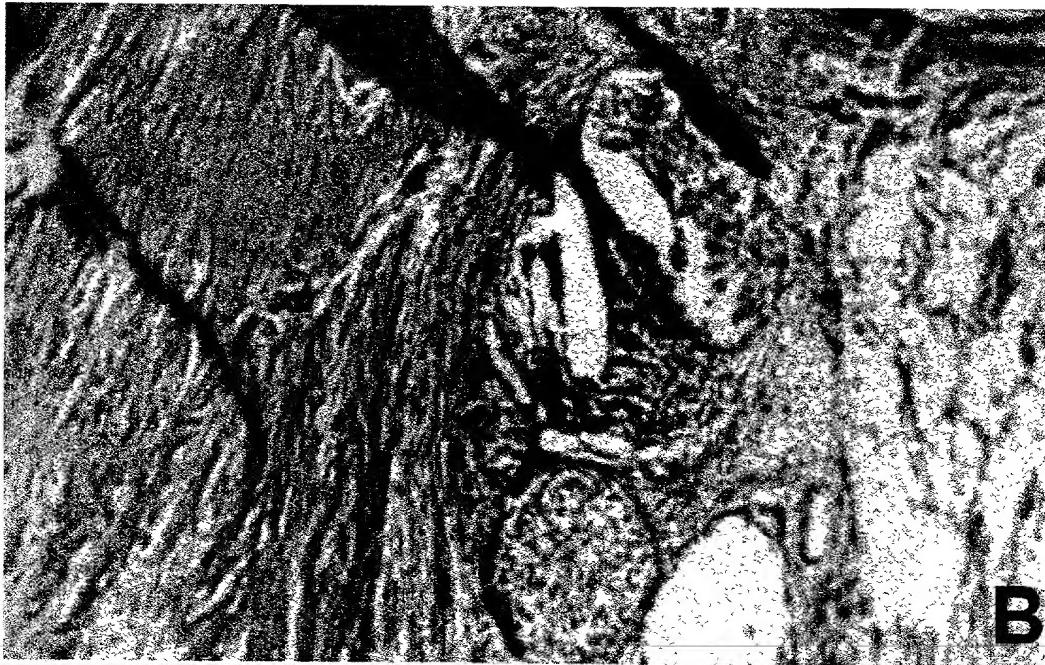

12804697.1 41801 1404C 042

FIG. 14

TITLE: COMPOSITIONS AND METHODS FOR THE REPAIR
AND CONSTRUCTION OF BONE AND OTHER TISSUE
INVENTOR: DR. CHIA NING CHANG
DOCKET NO.: 01779784



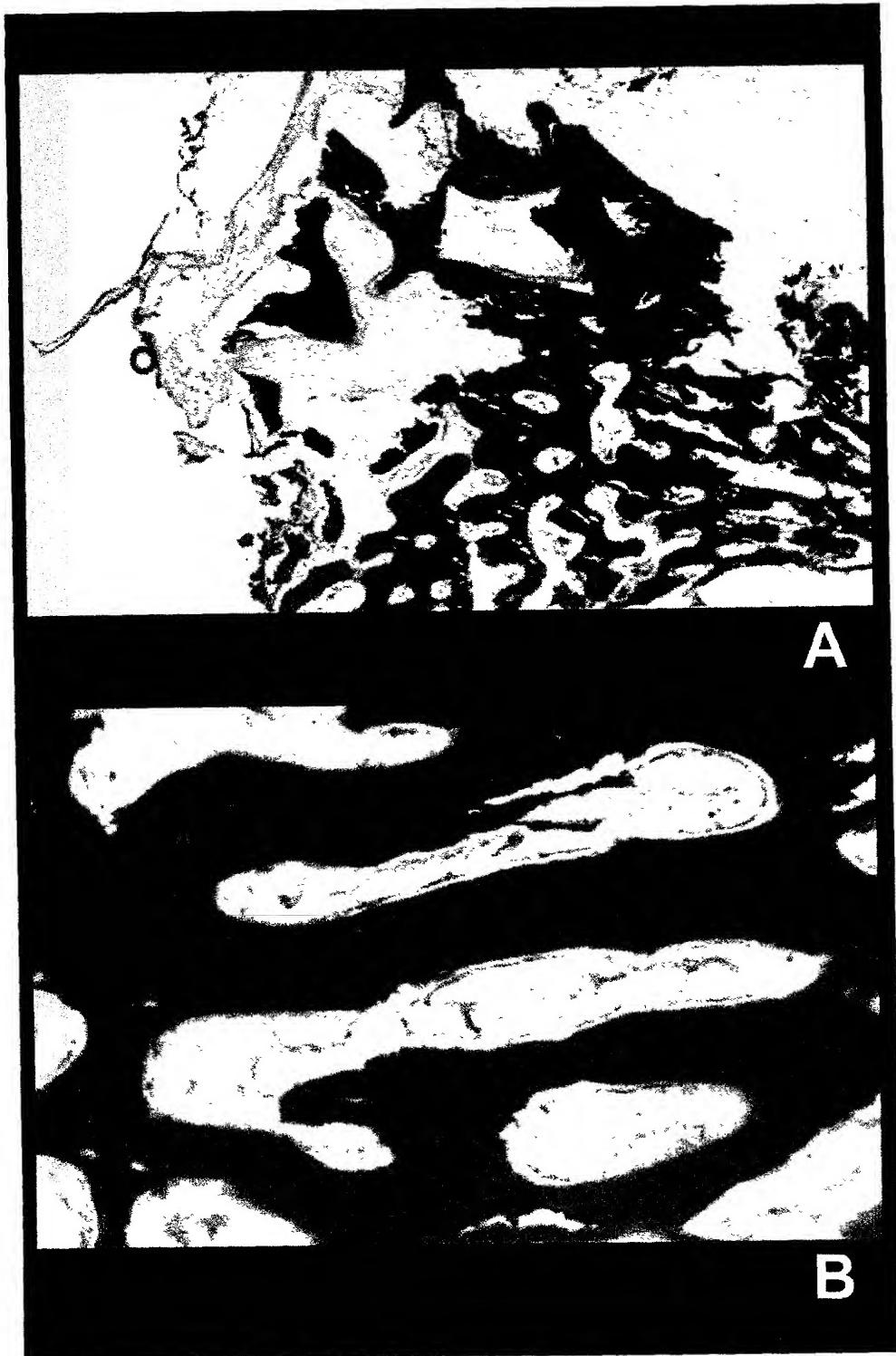

12804698.1 41801 1404C 042

FIG. 15

TITLE: COMPOSITIONS AND METHODS FOR THE REPAIR
AND CONSTRUCTION OF BONE AND OTHER TISSUE
INVENTOR: DR. CHIA NING CHANG
DOCKET NO.: 01779784

